

# Research Journal of Pharmaceutical, Biological and Chemical Sciences

# Diagnostic Fine Aspiration Cytology of Papillary Carcinoma of Thyroid.

# Jamaiyar A\*.

Dept of Pathology, Rajendra institute of medical sciences, Ranchi . A/111, satellite colony, Ranchi-834004

# ABSTRACT

Papillary Carcinoma appears as an irregular solid or cystic mass or nodule in a normal Thyroid Parenchyma .Fine needle aspiration cytology is a rapid, reliable, conclusive and cost effective diagnostic tool and Pathologists should be aware of the cytological features of such lesions so as to avoid diagnostic pitfalls. **Keywords**: Fine needle aspiration cytology, papillary carcinoma of Thyroid



\*Corresponding author



#### INTRODUCTION

Papillary carcinoma is the predominant form of thyroid malignancy. Females are more affected than males. It can present in any age group, the mean age at the time of initial diagnosis being approx. 40 yrs. Diagnosis using FNAC also requires awareness of the disease. There i8s evidence of increase of papillary carcinoma in Hashimotosthyroiditis. The incidence of Thyroid cancer, especiallyPC has been steadily increasing. Irradiation during the first two decades of life is particularly carcinogenic to the thyroid(after a latent period of 20 yrs)Genetic studies of PC show that these are monoclonal tumours and activation of a new oncogene named Papillary thyroid carcinoma (PTC) has been identified in 20-30% of these tumours.

FNAC is considered the best first line diagnostic procedures for a thyroid nodule .It is imperative to use this as a diagnostic aid in these cases. Proper evaluation of aspirates in these cases can avoid unnecessary surgeries.

#### CASE REPORT

A 35 years old, female,Phula Devi, presented with a firm swelling nodular in the midline of neck, on local examination, Size was 2cms x2cms,moved with deglutition, non tender, with normal temperature. Her haematological profile and blood chemistry and thyroid function test was doneCBC-- TLC- 10400, Neut-28%,lymph-55%,E- 16%, m-01%,B-0%,Plt-2.97 lakhs, TotalRbc- 4.33 mill/IPCV-38.1 MCH --30.9 MCHC --35.2 MCV—88 Blood Sugar (random) – 96.5 mg/dl,S. urea – 20.7mg/dl, S.Crt. –0.87 mg/dlT3-91.5, T4-7.1, TSH-4.34 Routine haematological and biochemical investigations revealed no abnormalities.USG of the Thyroid showed a well definedHypoechoic (Left lobe ) of Thyroid .

Aspiration was done using a 10 mL syringe and a 25 gauge needle to yield a blood mixed aspirate.FNAC was carried out and wet fixed smears were stained by papinicolaou (PAP)stain and air dried smear were stained by May GrunwaldGiemsa stain The smear was stained with H and E ,Papanicolaou and MGG stains . The results of the histopathological investigation wereconsistent with the diagnosis of papillary carcinoma made earlier.

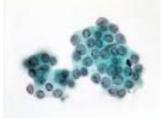

(PAPX100) Showing Pappillary cluster

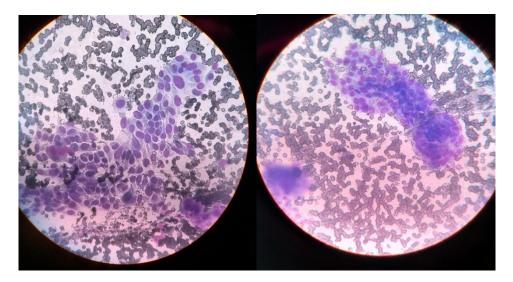

(MGGX400) Monolayered clusters of tumour cells in PC

6(3)

FNACof thyroid show rich cellularity comprising monolayer sheets with papillary architecture ,multilayered syncytial fragments or branched sheets , microacini and papillary fragments of follicular cells with enlarged nuclei with irregular contour. Some of the nuclei show longitudinal grooves and occasional intranuclear inclusions and pale finely granular chromatin, with presence of inspissited or gummy colloid, consistent with neoplastic pathology, Papillary Carcinoma of Thyroid.

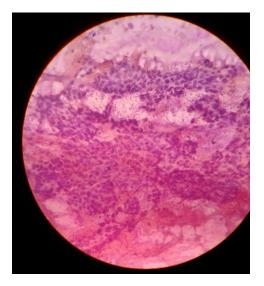

HPE Pappillary carcinomaof Thyroid

The best diagnostic feature of papillary thyroid carcinoma are finely dispersed chromatin , and nuclear envelope irregularity. The chromatin of a papillary thyroid carcinoma is dispersed into very fine particles and since much of the chromatin is smoothly adherent to the nuclear envelope, even a tiny fold will cause the nuclear envelope associted chromatin to appear as a linear aggregate or longitudinal groove.

## DISCUSSION

Papillary Ca appears as an irregular solid or cystic mass or nodule in a normal thyroid parenchyma. The other close differential diagnosis is oncocytic (oxyphilic) variant of papillary carcinoma The Thyroid is particularly sensitive to effects of ionizing radiation.

Both accidental & medical exposure to ionizing radiation has been linked to increased risk for thyroid cancer. Other conditions predisposing toPapillary thyroid cancer include oral contraceptive, benign thyroid nodule , late menarche & late age of first birth. Thyroid carcinoma is common in persons of all ages , with a mean age of 49 yrs.

## REFERENCE

- [1] Wong CK, Wheeler MH. Thyroid nodules: rational management World J Surg 2000;24:934-41.
- [2] MeahFA, Qureshi MA. Managing the solitary thyroid nodule medJM 1998;453-6
- [3] Jayaram G. atlas and text of thyroid cytology.New Delhi.Arya publications2006;24-6
- [4] Schenider DF, Mazelith, Lubrer SJ etal. Cancer of the endocrine system :niederhuber JE, Armitag JO,DoroshawJH,etal,eds. Abeloffs Clinical oncology, 5<sup>th</sup> edition .Philadelphia: Elsevier Churchill Livingstone 2013; Chap 71 National Comprehensive Cancer Network.NCCN Clinical practice guidelines in oncology; Thyroid carcinoma Version 2.2013
- [5] JayaramgG. Atlas and text of Thyroid Cytology

6(3)