

# Research Journal of Pharmaceutical, Biological and Chemical Sciences

# An Ensemble Based System for Micro aneurysm Detection and Diabetic Retinopathy Grading Using Preprocessing and Candidate Extractors.

# A Sabarivani\*

Faculty of Electrical and Electronics Engineering, Department of Electronics and Instrumentation Engineering, Sathyabama University, Chennai, Tamil Nadu, India.

#### ABSTRACT

We propose an ensemble-based framework to improve micro aneurysm detection. not like the wellknown approach of considering the output of multiple classifiers, we tend to propose a mix of internal parts of aneurysm detectors, specifically preprocessing strategies and it will be the candidate micro extractors. We've evaluated our approach for micro aneurysm detection. Where this rule is presently stratified as initial, and in addition on two different databases. A key feature to recognize DR is to detect micro aneurysms (MAs) in the fundus of the eye. The importance of handling MAs are twofold. First, they are normally the earliest signs of DR; hence their timely and precise detection is essential. On the opposite hand, the grading performance of computer-aided DR screening system extremely depends on MA detection. During this paper, we have a tendency to propose a MA detector that has exceptional results from each aspect. Manual grading is slow and resource hard-to-please, so several efforts have been made to establish an automatic computer-aided screening system. However, the detection of micro aneurysms is still an open issue. Micro aneurysm appear as small circular dark spots on the surface of the retina .the most common appearance of micro aneurysms is near thin vessels, but they cannot actually lie on the vessels. In some cases, micro aneurysms area of the candidate unit laborious to differentiate from elements of the vessel systemAn exhaustive quantitative analysis is also given to prove the superiority of our approach over individual algorithms. we tend to conjointly investigate the grading performance of our methodology, that is tested to be competitive with alternative screening systems.

Keywords: Matlab, image Processor, Digital computer, display, hard copy Device, Digitizer, Mass storage.



\*Corresponding author



#### INTRODUCTION

The term digital image refers to process of a two dimensional image by a electronic computer. During a broader context, it implies digital process of any two dimensional knowledge. A digital image is an array of real or advanced varieties described by a finite number of bits. A picture given within the kind of a transparency, slide, photograph or an X-ray is initial digitized and keeps as a matrix of binary digits in memory board. This digitized image will then be processed and displayed on a high-resolution TV monitor. For show, the image is keep during a rapid-access buffer memory that refreshes the monitor at a rate of twenty five frames per second to supply a visually continuous show. fig one shows the diagram for the image process system.

#### A. The Image Processing System

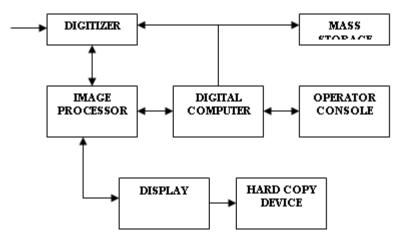

Fig 1 Block Diagram For Image Processing System

#### PROPOSED SYSTEM

In this paper, we propose an effective MA detector based on the combination of preprocessing methods and candidate extractors. We offer associate ensemble creation framework to pick out the simplest combination. Associate degree complete quantitative chemical analysis is additionally given to prove the prevalence of our approach over individual algorithms. We tend to additionally investigate the grading performance of our methodology that is verified to be competitive with alternative screening systems. Diabetic retinopathy (DR) is the most common cause of blindness in the developed countries. Micro aneurysms (MAs) are early signs of this illness, that the detection of those lesions is crucial within the screening method. DR willbe prevented and its progression can be slowed down if diagnosed and treated early. A proper medical protocol has been established, however the particular grading needed for cosmology has been performed manually. Manual grading is slow and resource demanding, so several efforts have been made to establish an automatic computer-aided screening system. However, the detection of micro aneurysms is still an open issue. Micro aneurysm appear as small circular dark spots on the surface of the retina .the most common appearance of micro aneurysms is near thin vessels, but they cannot actually lie on the vessels. In some cases, micro aneurysms square measure laborious to differentiate from elements of the vessel system. A key feature to recognize DR is to detect micro aneurysms (MAs) in the funds of the eye. Firstly, they are normally the earliest signs of DR; hence their timely and precise detection is essential. Secondly, the grading performance of computer-aided DR screening systems highly depends on MA detection. During this paper, we have a tendency to propose a MA detector that has exceptional results from each aspect. The proposed ensemble based MA detector outperforms the current individual approaches in MA detection. It has been also proven that the framework has high flexibility for different datasets. Since it is a serious disease, it has to be detected as soon as possible in order to prevent blindness affecting the diabetic patients so in future it helps to detect the micro aneurysm in the diabetic patients at an earlier stage. As doctors of currently couldn't ready to designation the condition of the illness we tend to are implementing this project which will help to diagnose and identify the condition of the disease whether it is in stage 1 or stage 2 or stage 3 and treatment can be given according to the condition of the disease. It will locate the area in the retina which has been affected by the disease which will help to enhance the diagnosis and act according to it. This project will reduce the number of diabetic

March – April

2015

RJPBCS

Page No. 1888

patients being affected by the disease and the number of patients getting affected from blindness can be gradually reduced which will protect the population amount from being decreased. It also detects the hard exudates present in the image and enhances the appearance of the image for the better diagnose.[1,3]

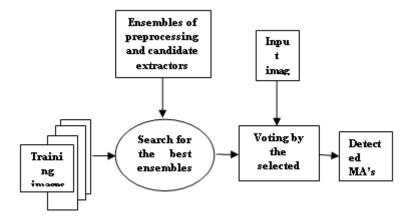

Fig.2. Block Diagram Of The Ensemble-Based Framework

# A. Retinal Image Capture

The retina can be observed and recorded using several methods including Fluorescence Angiograms (FA), Transient Visual potential difference (TVEP) or bodily structure camera. solfa syllable may be a medical estimation tool that injects glow in into the body before image capture thus vessel options (arteries, capillaries and veins) can standout and be photographed. Although FA produces very clear gray-scale retinal images as seen in Fig. 3 (a), it is not well-accepted by patients because of its intrusive nature. TVEP applied by, measures an electrical response produced when the retina is stimulated. The procedure for generating a TVEP signal is complicated and time-consuming which makes it unpopular. Therefore, it is essential to develop a safe, fast, easy, and comfortable way to observe and capture the retina. The analysis of color retinal images seen in Fig. 3 (b) (aka fundus image, produced by a fundus camera displayed in Fig. 3) is viewed as this feasible approach because the acquisition of color retinal images is non-intrusive, very fast and easy. A fundus camera is essentially a specialized microscope with an attached camera that allows you take photographs of the interior surface of the eye. Processing of color retinal images taken with a fundus camera is usually conducted in its green channel since vessels and vessel like structures have the highest contrast with background, evident in Fig. 3 (b).

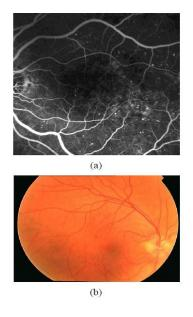

Fig.3. Most Common Diabetic Retinopathy Screening Techniques (A) Fa And (B) Color Retinal Image

March – April

2015

RJPBCS

Pa



#### B. Abnormalities Associated With The Eye

Abnormalities associated with the eye can be divided into two main classes, the first being disease of the eye, such as cataract, conjunctivitis, blepharitis and glaucoma. The second group is categorized as life style related disease such as hypertension, arteriosclerosis and diabetes. When the retina is been affected as a result of diabetes, this type of disease is called Diabetic Retinopathy (DR), if not properly treated it might eventually lead to loss of vision. Ophthalmologists have come to agree that early detection and treatment is the best treatment for this disease. DR occurrence has been generally categorized into three main form viz BDR, PDR, SDR.

#### C.Micro aneurysms:

These are the first clinical abnormality to be noticed in the eye. They may appear in isolation or in clusters as tiny, dark red spots or looking like tiny Hemorrhages within the light sensitive retina. Their sizes ranges from 10-100 microns i.e. less than 1/12th the diameter of an average optics disc and are circular in shape, at this stage, the disease is not eye threatening.

#### D. Hemorrhages:

Occurs in the deeper layers of the retina and are often called 'BLOT' hemorrhages because of their round shape.

#### E. Hard Exudates:

These are one of the main characteristics of diabetic retinopathy and can vary in size from tiny specks to large patches with clear edges. As well as blood, fluid that is rich in fat and protein is contained in the eye and this is what leaks out to form the exudates. These can impair vision by preventing light from reaching the retina.

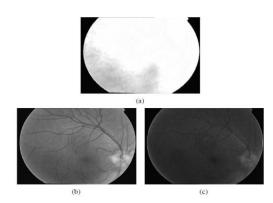

Fig.4.The Corresponding Color Bands Red (A), Green (B) And Blue C) Of The Color Retinal Image

#### F.Micro aneurysm Features

Micro aneurysms are the dilation of retinal capillaries. They are round intra-retinal lesions ranging from 10 to 100 micrometers in size and red in color. The cross-section of a micro aneurysm exhibits a Gaussian distribution. Fig.3.8 illustrates examples of different micro aneurysms taken from color retinal images. The top part shows their original format while the bottom depicts them in the green channel (so their shape is more visible). Researchers at the European Association for the Study of Diabetes 45th Annual Meeting in Vienna, Austria, reported that an increase in the number of retinal micro aneurysms is associated with worse retinopathy prognosis in patients with Type 1 or 2 diabetes.

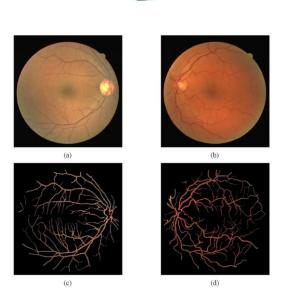

Fig.5.Two Fundus Images (A), (B) And Its Corresponding Vessel Map (C), (D).

# F. Optic Disc Features

The optic disc (OD) or optic nerve head, another commonly used name, is a vertical oval with average dimensions of 1.76mm (horizontally)  $\times$  1.92mm (vertically), and situated 3-4mm to the nasal side of the fovea . There are no receptors in this part of the retina since all of the axons of the ganglion cells exit the retina to form the optic nerve. In fundus imaging the OD is usually brighter than its surrounding space, and is that the convergence of the retinal vessel network. This can be seen in Fig.5 which shows four different ODs.[4,7]



Fig.6. Examples Of Different Micro aneurysms Shown On The Top With Its Equivalent Green Channel

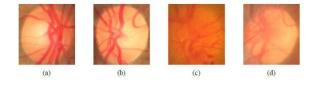

Fig .7. Four Cropped Images Of The Optic Disc

# DIABETIC EYE DISEASES

There are a number of reasons that can cause reduced visual acuity, visual impairment and blindness. In diabetic eye diseases, the cause of visual disturbances is in most cases related to those vascular changes diabetes is causing to the eye. The discussion in this section concentrates on the diabetic eye diseases that encompass a group of eye problems, such as diabetic retinopathy, cataract, neovascular glaucoma and diabetic neuropathies. The section discusses how the symptoms of the diabetic eye diseases emerge and how they affect the vision. The effect of the diabetic eye diseases on vision is illustrated in Fig 8.





(d)

#### Fig.8. Influence Of Diabetes On Vision: (A) Normal Vision; (B) Diabetic retinopathy; (C) Cataract; (D) Neovascular Glaucoma

#### A. Glaucoma

Glaucoma could be a malady caused by magnified pressure level (IOP) ensuing either from a malformation or malfunction of the eye's voidance structures. Left untreated, AN elevated IOP causes irreversible harm the optic tract and retinal fibers leading to a progressive, permanent loss of eye vision. Early treatment will slow, or detection and perhaps halt the progression of the malady. the attention perpetually produces liquid, the clear fluid that fills the anterior chamber fluid that (the area between the tissue layer and iris). The liquid filters out of the anterior chamber through a posh system. The fragile balance between the assembly and voidance of liquid determines the eye's pressure level (IOP). Most people's IOPs fall between eight and twenty one. However, some eyes will tolerate higher pressures than others. That's why it's going to be traditional for one person to own a better pressure than another.

#### B. Cataract

Cataract is defined as a decrease in the clarity of the lens which gradually degrades the visual quality. In hyperglycemia, the opafication in the posterior pole of the lens is caused by the changed metabolism of the lens epithelial cell (posterior sub capsular (cataract). Since the lens is responsible for focusing light to the retina, the cataract block sand distorts the light passing through the lens making the imaging of eye fundus difficult. Therefore, a cataract is a common annoyance in the diagnosis of diabetic retinopathy. Typical visual effects are decreased sensitivity to the light, blurred vision, difficulty with glare and dulled colors. The disease is common for older people since it is usually related to aging and develops gradually in time. In rare occasions, the disease is present at birth or in early childhood, however there are many reasons for the sickness to occur earlier in life, like severe eye trauma and polygenic disease. It is approximated that cataract occur 10-15 years earlier in people with diabetes which is related to the fluctuation of the blood sugar levels.

#### C.Diabetic Retinopathy

Diabetes may be find the illness that happens once the duct gland doesn't secrete enough hypoglycemic agent or the body is unable to method it properly. Hypoglycemic agent is that the internal secretion that regulates the amount of sugar (glucose) within the blood. Polygenic disease will have an effect on kids and adults. Patients with polygenic disease are additional probably to develop eye issues like cataracts and eye disease, however the disease's result on the tissue layer is that the main threat to vision. Most patients develop diabetic changes within the tissue laver when more or less twenty years. The result of polygenic disease on the attention is termed diabetic retinopathy. Over time, polygenic disease affects the vascular system of the tissue layer. The earliest section of the illness is thought as background diabetic retinopathy. During this section, the arteries within the tissue layer become weakened and leak, forming tiny, dot-like hemorrhages. These leaky vessels typically because swelling occurs or edema will occur within the tissue layer and minimized vision. Consecutive stage is thought as proliferative diabetic retinopathy. During this stage, circulation issues cause areas of the tissue layer to become oxygen-deprived or anemia. New, fragile, vessels develop because the vascular system makes an attempt to take care of adequate gas levels among the tissue layer. This is often referred to as revascularization. Sadly, these delicate vessels hemorrhage simply. Blood might leak into the tissue layer and vitreous, inflicting spots or

March – April

2015

RJPBCS

6(2)

Page No. 1892



floaters, at the side of minimized vision. Within the later phases of the illness, continuing abnormal vessel growth and connective eye layer and tissue might cause serious issues like visual disorder and eye disease.

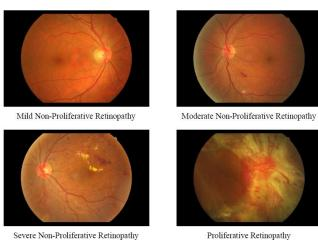

Fig.9.Retinal Images to Show The Different Stages Of Diabetic Retinopathy

# **MICROANEURYSM DETECTION**

Micro aneurysms can be detected by pixel classification, mathematical morphology, the fusion of the two, template-based and supervised learning. A description of each is provided below.



Fig.10.Using Traditional Edge Detection Methods To Enhance Retinal Blood Vessels Sobel (A), Prewitt (B), Roberts (C), Laplacian Of Gaussian (D) And Canny (E).

# A. Preprocessing

In this section, we present the selected preprocessing strategies that we have a tendency to deliberate to be applied before corporal punishmentMA candidate extraction. The choice of the preprocessing technique and candidate extractorcomponents for this framework is a challenging task. Comparison of preprocessing strategies dedicated to MA detection has not been revealed however. Since preprocessing methods need to be highly interchangeable, we must select algorithms that can be used before any candidate extractor and do not change the characteristics of the original images unlike e.g., shade correction. We also found some techniques to generate too noisy images for MA detection (histogram equalization adaptive histogram equalization or color normalization).Thus; we've elect ways that area unit well-known in medical image process and preserve image characteristics. Naturally, well being planned system will be improved within the future with adding new ways. In detecting abnormalities

March – April

2015

RJPBCS



associated with fundus image, the images have to be preprocessed in order to correct the problems of uneven illumination problem, non sufficient contrast between exudates and image background pixels and presence of noise in the input fundus image. Aside from aforementioned problems, this section is also responsible for color space conversion and image size standardization for the system.[8,9]

#### B. Walter-Klein Contrast Enhancement

This walter-klein preprocessing techniques such as boost the distinction of complex body part pictures by applying a grey level transformation mistreatment the subsequent operator:

$$f' = \begin{cases} \frac{\frac{1}{2} (f'_{\max} - f'_{\min})}{(\mu - f_{\min})^{r}} \cdot (f - f_{\min})^{r} + f'_{\min}, f \leq \mu \\ -\frac{\frac{1}{2} (f'_{\max} - f'_{\min})}{(\mu - f_{\max})^{r}} \cdot (f - f_{\max})^{r} + f'_{\max}, f \geq \mu \end{cases}$$
  
Where

{fmin, . . . , fmax}, {f\_min . . . . f\_max} are the intensity levels of the initial and also the increased image, severally is the mean value of the original grayscale image and

r∈ R is a transition parameter.

#### C. Contrast Limited Histogram Equalization

Contrast restricted adjective bar is a Histogram chart exploit (CLAHE) could be a widespreadtechnique in biomedical image processing is thatsince it's terribly effective creating the sometimes fascinating salient elements is additional visible The image is split into disjoint regions, and in every region native bar chart effort is applied Then, the boundaries between the regions are eliminated with a bilinear interpolation. The main objective of this method is to define a point transformation within a local fairly large window with the assumption that the intensity value within it is a stoical representation of local distribution of intensity value of the whole image. The local window is assumed to be unaffected by the gradual variation of intensity between the image centers and edges. the purpose transformation distribution is localized around the mean intensity of the window and it covers the entire intensity range of the image.

Consider a running sub image W of N X N pixels centered on a pixel P (i,j), the image is filtered to produce another sub image P of (N X N) pixels according to the equation below

$$p_n = 255 \cdot \left( \frac{[\emptyset_w(p) - \emptyset_w(Min)]}{[\emptyset_w(Max) - \emptyset_w(Min)]} \right)$$

Where

$$\phi_w(p) = \left[1 + exp\left(\frac{\mu_w - p}{\sigma_w}\right)\right]^{-1}$$

And soap and Min area unit the utmost and minimum intensity values within the whole image while  $\mu_w$  and  $\sigma_w$  indicate the local window mean and standard deviation which are defined as:

$$\mu_w = \frac{1}{N^2} \sum_{(i,j)\in(k,l)} p(i,j)$$
$$\sigma_w = \sqrt{\frac{1}{N^2} \sum_{(i,j)\in(k,l)} (p(i,j) - \mu_w)^2}$$

As a result of this adaptive histogram equalization, the dark area in the input image that was badly illuminated has become brighter in the output image while the side that was highly illuminated remains or reduces so that the whole illumination of the image is same.

March – April

2015

RJPBCS

Page No. 1894



#### D. Vessel Removal And Extrapolation

We investigate the effect of processing images with the complete vessel system being removed based on the idea proposed. We extrapolate the missing parts to fill in the holes caused by the removal using the in painting algorithm presented. MAs appearing near vessels become more easily detectable in this way.

#### E. Illumination Equalization

This preprocessing method aims to reduce the vegetating effect is caused by uneven illumination of retinal pictures. Every picture element intensity is about in step with the subsequentformula:

$$f' = f + \mu_d - \mu_l$$

Where f, f' are the original and the new pixel intensity values, respectively,  $\mu d$  is the desired average intensity, and  $\mu l$  is the local average intensity. MAs showing on the border of the membrane area unit increased by this step.

#### F. No Preprocessing

We also consider the results of the candidate extractors obtained for the original images without any preprocessing. That is, we formally consider a "no preprocessing" operation, as well.[10,11]

#### MODULE 2

#### A. Candidate Extractors

Candidate extraction could be a method that aims to identify any objects within the image showing MA-like characteristics. Individual MA detectors think about totally different principles to extract MA candidates. during this section, we provide a brief outline of the candidate extractors involved in our analysis. Again, even as for preprocessing ways, adding new MA candidate extractors might result in more improvement within the future. A outline on the key variations of the candidate extractor algorithms and their performance measured within the Retinopathy on-line challenge (ROC) coaching dataset

#### B. Walter

In our approach, color pictures input from the anatomical structure camera square measure at first resized to a regular size of  $768 \times 576$  pixels whereas maintaining the initial ratio. we tend to choose the inexperienced channel for all our operations as a result of retinal pictures square measure nearly always saturated within the red channel and have terribly low distinction within the blue channel. A closing operation is performed on the inexperienced channel image mistreatment 2 totally different sizes of a structuring part (filter). Closing operation is outlined as dilation (Max filter) followed by erosion (Min filter). The formulations of dilation and erosion for grey scale pictures square measures follows.

#### DILATION

$$A \oplus B = A_1(x, y) = \sup_{i, j \in b} \left( A(x-i, y-j) + B(i, j) \right)$$

EROSION

AO 
$$B = A_1(x, y) = \sup_{i, j \in b} (A(x-i, y-j) + B(i, j))$$

Where a is that the input image, B and B1 square measure the structuring components or masks used for dilation and erosion severally and b1 square measure grids that the over structuring components square measure outlined. Dilation in grey scale enlarges brighter regions and closes tiny dark regions. The erosion is critical to shrink the expanded objects back to their original size and form. The dark regions closed by dilation don't reply to erosion. Thus, erosion of the vessels being skinny dark segments arranged out on a brighter background square measure closed by such a closing operation. A subtraction of the closed pictures across two totally different scales can therefore offer the vas segments of the inexperienced channel image. The operation is as follows: we have a tendency to use a disk formed structuring component for morphological operations. The radius of the larger disk (S2) is mounted at a high price(we use half dozen pixels for a picture of size 768 × 576 pixels) so all the vessels together with the most vas get

March – April

2015

RJPBCS

Page No. 1895



closed. the dimensions of the structuring component is chosen supported that describes the blood vessels to be starting from one.5-6 pixels in radius on a mean. S1 is chosen adaptively as follows:

1 or 2 pixels below S2 if we want to obtain only the thicker vessels emanating from the optic disk.At least 4 pixels below S2 to obtain the entire blood vessel network. Criterion one is employed for point localization whereas criterion two is employed in small aneurysms and hemorrhages detection.The image C' is threshold (90% of the maximum intensity) and median filtered to obtain the binary image of the blood vessels (U).Morphological thinning is then performed on U to obtain the skeleton of the blood vessel network. Thinning operation is implemented as U – (U  $\Theta B1 - \overline{U} \Theta B2$ ), where B1 and B2 are disjoint structuring elements and  $\overline{U}$  is the complement of the image U Noise will occur within the cut image typically within the type of dots. A 2 × 2 median filtering operation is performed to remove the isolated specks of noise. The vessel segments being connected structures area unit unaffected by this operation. An additional source of noise in retinopathy images could be exudates, the removal.

#### C. Spencer

From the input funds image, the tube-shaped structure map is extracted by applying twelve morphological top-hat transformations with twelve turned linear structuring components (with a radial resolution 15°). Then, the tube-shaped structure map is deducted from the input image, that is followed by the applying of a Gaussian matched filter. The ensuing image is then binaries with a set threshold. Since the extracted candidates aren't precise representations of the particular lesions, a part growing step is additionally applied to them. whereas the first paper is written to sight MAs on visible light angiographic pictures, our implementation relies on the changed version revealed by Fleming.

#### D. Zhang

In order to extract candidates, this technique constructs a greatest correlation response image for the input retinal image. this can be accomplished by considering the greatest coefficient of correlation with 5 Gaussian masks with completely different customary deviations for every component. The greatest correlation response image is threshold with a hard and fast threshold worth to get the candidates. Vessel detection and region growing is applied to cut back the number of candidates, and to figure out their precise size, severally.

#### E. Lazar

Pixel-wisecross sectional profiles with multiple orientations square measure wont to construct a multidirectional height map. this map assigns a collection of height values that describe the excellence of the from its surroundings during a specific direction. during a changed construction attribute hap step, a score map is built from that the MAs square measure extracted by thresholding.[12]

#### STEPS INVOLVED IN PREPROCESSING AND CANDIDATE EXTRACTION

#### A. Preprocessing Methods

#### A.1. Walter Klein Contrast Enhancement:

This walter contrast preprocessing methodology aims to boost the distinction of bodily structure pictures by applying a grey level transformation exploitation the operator(f').

(1)distribution the conductor preprocessing operation at intervals the variable [wali].
(2)Computing the mean of the intensity values of original image (i) and distribution into the variable (mu).
(3)Assign constant(r)=2
(4) to (7)

Finding the and therefore the largest components within the array and assignment it into the minimum and most intensity levels of the initial and increased image. Where, (8) f min - minimum intensity level of the original image.



fmax - most intensity of the first image.

f\_min – minimum intensity of the improved image.

f\_max – most intensity of the improved image.Returns a n-dimensional array with the same elements as the original image(i) but reshaped to size(i).(9) to (18)

(20)Implementing the formula given in base paper.

 $\mu$ -is the common of the initial gray scale image.

f=ii(f)

 $f'=f_min(f)$  is that the increased image.Performing the reshape operation for the f\_im and assign it into the variable (wali). (21) to (22) Finally displayed the Walter Klein contrast enhanced image.

# A.2. Clahe (Contrast Limited Adaptive Histogram Equalization):

(1) Assign the CLAHE operation into the variable [hhi].

(2). playing the adaptation bar chart leveling to the initial image.(used to boost the distinction of the image) (3) to (4)

Displaying the CLAHE image.

A.3. Vessel Removal Method:

Detect MA appearing near vessel and enhance it.

(1) Serial the vessel removal operation of the variable [B].

(2) Performing the in painting algorithm for conversion of image to double precision type.

(3) to (4)

Displaying the vessel removed image.

A.4. Illumination Equalization:

(1) Assign the illumination deed operation into the variable (f) (3) Assigning the corrected intensity value.
(4) Converting the elements of original image(i) into uint8 and then compute the mean of the intensity values

and then assign into the variable [inn]

inn – local avg intensity.

(5) Subtract the local int. value from the desired integer value.

(6)New element intensity worth (by practice of the formula)

(7) to (8) Displaying the sick equal image.

A.5 .NO PREPROCESSSING:

(1) Assign the no preprocessing, operation into the variable i.

(2) to (4) show the no preprocessing. Candidate Extractors

B.1Walter:

This method aims to find all sufficiently small dark patterns on the inexperienced channel. Finally, a double threshold is applied.medfilt2 performs median filtering of the matrix in 2-D.Shade corrected image=medfilt image – original image Creating disk shaped structuring element operation. Where R- radius(R=7).Performing morphological closing operation on the shaded image with the strel.The morphological close operation is a dilation candidate extractorsfollowed byerosion, exploitation constant structuring component for each operations.Imfill fills the holes in the shade (vess).Computes a global threshold (level) and assign into the variable mount. Thres=max() returns Associate in Nursing array (thres) an equivalent size because the variables (alp) and (inn) with the largest elements taken from alp or inn.Product the subtracted image and the thres and assign into the varblfves.Displaying the output fig.

2015

RJPBCS



#### B.2.Fleming:

From the input fundus image, the vascular map is extracted by applying twelve. Morphological top-hat with twelve revolved linear transformations structuring parts(With а radial resolution fifteen •). making aline formed structuring component with the distance(LEN =9). Creating an empty array with the cell function. Performing morphological opening for the shade corrected image with the strel.Assign this output image into the variable (ope).Note down the 1<sup>st</sup> pixel from the all twelve revolved linear components so realize the easy lay worth out of twelve pixels. Likewise repeat it for the whole pixels within the twelve parts. And write all the soap. value within the array format and assign into the variable (vas). Then the vascular map is subtracted from the shade corrected image and then assign into the variable (ima\_les). Apply Gaussian filter. Perform imfilter operation (Filters the multi-D array(ima\_les) with the multi-D filter(h)) and then assign in to the verbal (im\_mat).Bwboundaries command traces the outside boundaries of objects, also as boundaries of holes within these objects, within the binary image and show the o/p figure.

#### B.3.Circular Hough Transformation:

With this technique, a set of circular objects can be extracted from the image. distribution the radius values in some vary.Imfindcircles command is employed to find the tiny circular spots among radius vary already such. Candidates are obtained by detecting circles on the images using circular Hough transformation.Find all the bright and dark circles in the image within the radius range and then draw blue lines at bright or dark circle edges.

#### B.4.Zhang:

In order to extract candidates, this method constructs a maximal correlation response image for the input retinal image.Applying Gaussian filter (five Gaussian masks with different standard deviations for each pixel).Perform convolution operation for the Gaussian filtered output image with the original image.Perform the maximal correlation coefficient operation for the convolution o/p and the original image.Find the largest element among the 5 correlated coefficient O/p and assign into the variable [mav map].The maximal correlation response image is threshold with a fixed threshold value to obtain the candidates i.e. converting the image into binary image.Display the output image i.e., in double precision format.Vessel detection and region growing is applied to cut back the amount of candidates, and to work out their precise size, severally.

#### B.5.Lazar :

Apply Gaussian filter and assign into the variable g (Gaussian filtered o/p).Perform the complement operation for the original image(which is converted to double precision format).Perform convolution operation for the Gaussian filtered o/p and complement of the original image.Returns a label matrix (bb), containing labels for the connected components. Apply average filter and assign into the variable h. Perform the convolution for the label matrix and therefore the avg. filtered o/p.

#### ENSEMBLECREATION

In this section, we describe our ensemble creation approach. In our framework, an ensemble E is a set of (preprocessing method, candidate extractor)or shortly (PP, CE)pairs. The meaning of a (preprocessing method, candidate extractor)pair is that first we apply the preprocessing method to the input image and then we apply the candidate extractor to this result. That is, such a combine can extract a group of candidates HE from the first image. If an ensemble E contains more (preprocessing method, candidate extractor)pairs, their outputs are fused in the following way:Take 10 training images. There may be around 5 methods present in Preprocessing. Candidate extraction is present next to preprocessing. Similar to preprocessing there are 5 techniques or methods present in Candidate extractors. For a single image, 25 combinations of results are available. Since there are 5 methods available in both preprocessing and candidate extraction, for each method in preprocessing 5 candidate extraction methods is processed .Then we should calculate the entropy for all 25 results. Then after calculating the entropy for the 25 methods, we can predict the best technique, considering whose entropy is highest. If third method's entropy is highest suggests that we have a tendency to verify that third one is that the best technique. Likewise, we should calculate for a set of 10 training images.

March - April

2015

RJPBCS

6(2)

Page No. 1898



By following the procedure mentioned above we can determine best techniques for 10 images. After analyzing the best techniques whose entropies are highest for 10 images, mentioned above, we can see that 3rd technique is repeated many times than other. So we can conclude that the 3rd technique is the best one.[13,14]

#### A.Proposed system Advantages

- The framework has high flexibility for different datasets.
- The detector to provide sufficient sensitivity and specificity rate.
- It gives accurate detection of MA.
- Compare to existing technique its computation time is low.

#### **RESULTS AND DISCUSSIONS**

To the gray scale image, firstly, we are applying the preprocessing technique 5 methods. second candidate extractor's technique is being applied five strategies. Therefore; we tend to get twenty five combinative pairs by fusing each techniques. From the resultant pairs we are choosing the best combinational pair using the entropy values obtained. Finally the input image is given to the selected pair and the area where the micro aneurysm is affected has been spotted and the stage of the disease has been detected.

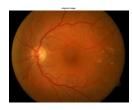

Fig .11. Original Image

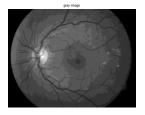

Fig.12. Grayscale Image

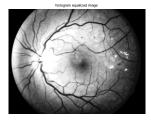

Fig.13. Histogram Equalization Image

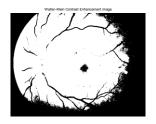

Fig.14. Walter–Klein Contrast Enhancement

March – April

2015

RJPBCS

6(2)

Page No. 1899



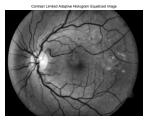

Fig.15.Contrast Limited Adaptive Histogram Equalization

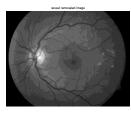

Fig .16. Vessel Removal AndExtrapolate

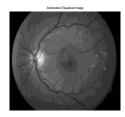

Fig .17. Illumination Equalization



Fig.18.walter.



Fig.19.Spencer

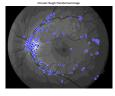

Fig .20. Circular Hough-Transformation

CANDITATE OUTPUT



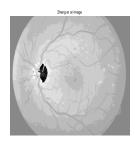

Fig .21.Zhang .



Fig .22.Lazar .

GRADE 0	MA=0
GRADE 1(MILD)	1≤MA≤5
GRADE 2(MODERATE)	5 <ma<15< td=""></ma<15<>
GRADE 3(SEVERE)	MA≥15

Each preprocessing image is being compared with each candidate extractor's image.

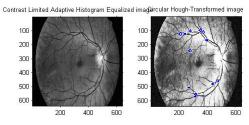

Fig .23. Best Combinational Image Pair

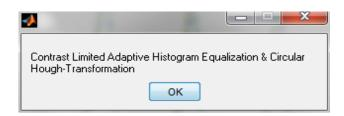



Condition:

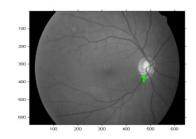

MILDCONDITION DIAGNOSTIC TEST PERFORMANCE PARAMETERS

Prevalence: 50.0% (7.0% - 93.0%)

#### CONCLUSION

In this paper, we have proposed an ensemble-based MA detector that has proved its high efficiency in an open online challenge with its first position. Our novel framework relies on a set of (preprocessing and candidate) pairs, from that a probe rule selects associate optimum combination. Since our approach is standard, we can expect further improvements by adding more preprocessing methods and candidate extractors. This will surely reduce the noise produced in the fundus of the eye and will also produce reassuring effect which was the drawback in the previous method implemented in the same fundus images. Thus the above two methods when added more will tremendously reduce the blurredness of the fundus images. As a result of which, it becomes easier to diagnose and is been detected with timely precision and less noise.

This is going to be an advantage for the doctors to diagnose the disease earlier and to treat it accordingly. It will also help to reduce the amount of diabetic patients being affected by the disease which will lead to blindness. However a proper screening system should contain other components, which is anticipated to extend the performance of this approach as good.

#### REFERENCES

- [1] Abramoff.M, Niemeijer.M, Suttorp-Schulten.M, Viergever.M.A, *and*VanGinneken.B "Evaluation of a system for automatic detection of diabetic retinopathy from color fundus photographs in a large population of patients with diabetes," Diabetes Care, vol. 31, 2007, pp. 193–198.
- [2] Antal.B, Hajdu, and Peto.T, "A multilevel ensemble-based system for detecting microaneurysms in fundus images," in Proc.4th IEEE Int.Workshop Soft Computing. Appl., 2010, pp. 137–142.
- [3] Antal.B and Hajdu.B, "Improving microaneurysm detection using an optimally selected subset of candidate extractors and preprocessing methods," Pattern Recog., vol. 45, no. 1, 2012, pp. 264–270.
- [4] Criminisi.A, Perez.P, and Toyama.P, "Object removal by exemplar based in painting," in Proc. IEEE Conf. Computing. Vision Pattern Recog, vol. 2, 2013, pp. II-721–II-728.
- [5] Fleming.A.D, Goatman.K.A, Philip.S, Prescott.G.J, and Sharp.P.F, "Automated grading for diabetic retinopathy: A large-scale audit using arbitration by clinical experts," Br. J. Ophthalmol., vol. 94, no. 12, 2010,pp. 1606–1610.
- [6] Jelinek.H.J, Luckie.A, Nixon.P and Worsley.J, "An automated microaneurysm detector as a tool for identification of diabetic retinopathy in rural optometric practice," Clin. Exp. Optom., vol. 89, no. 5, 2006, pp. 299–305.
- [7] Niemeijer.M, Prokop.M, vanGinneken.B, and Viergever.M.A, "On combining computer-aided detection systems," IEEE Trans. Med. Image., vol. 30, no. 2, 2011, pp. 215–223, Feb.
- [8] Niemeijer.M, Quellec.G, Roux.C, Sanchez.C, Wu.X, You.J, and Zhang.B, "Retinopathy online challenge: Automatic detection of microaneurysms in digital color fundus photographs," IEEE Trans. Med. Image., vol. 29, no. 1,2010, pp. 185–195.
- [9] Ravishankar.S, "Automated feature extraction for early detection of diabetic retinopathy in fundus images," in Proc. IEEE Conf. Comput. Vision Pattern Recog, 2009, pp. 210–217.
- [10] Spencer.T, and Sharp.P.F, "An image-processing strategy for the segmentation and quantification of microaneurysms in fluorescence angiograms of the ocular fundus," Comput. BiomedRes., vol. 29, 2009, pp. 284–302.

March – April



- [11] Walter.T "Automatic detection of microaneurysm in color fundus images of the human retina by means of the bounding box closing," Lecture Notes inComputer Science, vol. 2526. Berlin, Germany: Springer- Verlag, 2002, pp. 210–220.
- [12] Walter.T, "Automatic detection of microaneurysms in color fundus images," Med. Image Anal., vol. 11, 2007, pp. 555–566,.
- [13] Youssif.A.A.A, "Comparative study of contrast enhancement and illumination equalization methods for retinal vasculature segmentation," in Proc. Cairo Int. Biomed. Eng. Conf., 2006, pp. 21–24.
- [14] Zuiderveld.K, "Contrast limited adaptive histogram equalization," GraphicsGems, vol. 4, 1994, pp. 474–485.