



Research Journal of Pharmaceutical, Biological and Chemical Sciences

Oronasal Fistula Due to the Unsuccesful Tooth Extraction 18 Years Ago.

Vucicevic Boras V^{1*}, Gabric Panduric D², Susic M², Seiwerth S³, Mlinaric Missoni E⁴, Lauc T⁵.

ABSTRACT

The female patient 65 years old presented with an ulcer located in the frontal part of the hard palate. Surgical exploration was performed and tip of the tooth root was found in the area. At the same time, oronasal communication was seen. Patohistological analysis showed subchronic inflammation and Aspergillus hyphae. The patient was immunosuppressed as she suffers from Takayashu syndrome and takes every other day 4 mg of methylprednisolone. We were concerned about finding of Aspergillus hyphe and we took mycological smears which turned out negative for Aspergillus. In this specific case, pathohistological finding of the fungal species was not accurate unlike mycological one.

Keywords: oronasal fistula, tooth, palate

¹Department of Oral medicine, School of Dental medicine, University of Zagreb and Clinical Hospital Center Zagreb, Kispaticeva 12, Zagreb, Croatia.

²Department of Oral surgery, School of Dental medicine, University of Zagreb and Clinical Hospital Center Zagreb, Kispaticeva 12, Zagreb, Croatia.

³Department of Pathology, Clinical Hospital Center Zagreb, Kispaticeva 12, 10,000 Zagreb, Croatia.

⁴CNIPH, Microbiological Service, Rockefellerova 2, Zagreb, Croatia

⁵Private dental laboratory, Ilica 19, 10 000 Zagreb.

^{*}Corresponding author



LETTER TO THE EDITOR

We report an unusual case of oronasal fistula which occurred 18 years after the tooth has been unsuccesfully extracted. The female patient 65 years old presented with an ulcer located in the frontal part of the hard palate. Clinically the lesion appeared as ulceration, however on the palpation it seemed that something hard was inside. Surgical exploration was performed and tip of the tooth root was found simoultaneously when biopsy was performed (Picture 1). Histopathological analysis showed chronic inflammation, remnants of the tooth as well as Aspergillus hyphae. Otherwise, the patient suffered from Takayashu syndrome and was taking methylprednisolone every other day 4 mg therefore she was immunosupressed so we were concerned whether she might have aspergillosis. Additionally, on the third visit fungal swabs were taken from the ulcer on the palate and from nasal cavity in order to exclude aspergillosis. However, finding showed only presence of candidal infection. Histopathological analysis showed subchronic inflammation mostly consisting of mononuclear inflammatory infiltrate, remnants of the tooth, and parts of the bone as well as hyaline septate hyphae, suggestive to hyphae of Aspergillus species. Otherwise, the patient suffered from Takayashu syndrome and was taking methylprednisolone (Medrol® 4 mg/day) therefore she was immunosuppressed so we were concerned whether she might have aspergillosis. Additionally, on the third visit fungal swabs and biopsy of nasal mucosa were taken in order to exclude aspergillosis, however, finding showed only presence of Candida infection. Fungal isolation was carried out using Sabouraud's glucose agar and Brain-Heart Infusion agar (BD Diagnostics). The ID32C method (bioMérieux) and morphology on cornmeal agar (BD Diagnostics) were used for the identification of Candida albicans isolate from biopsy sample. In vitro susceptibility profiles of C. albicans isolate to flucytosine, amphotericin B, fluconazole, itraconazole and voriconazole were determined by ATB FUNGUS 3 (bioMérieux) microdilution method, while the results were interpreted according to EUCAST recommendations. On the basis of minimal inhibitory concentrations (MICs) C. albicans isolate was susceptible to all tested antifungal agents. CBCT was taken as well and the finding showed that wide oronasal fistula exists. From time to time patient experienced pain in the upper right side of the maxilla. She was sent to x-rays of the maxillary sinuses few times and the medical doctor concluded that she had sinusitis and was prescribed antibiotics (amoxicillin trihydrate and clavulanic acid, Klavocin® for 10 days). At the end it seems that tip of the tooth was placed in the maxilla during the extraction of the tooth 11 which occurred 18 years ago and which resulted in bone sequestration and tooth as well. Apart from immunossuppressive therapy the patient was taking antihypertensive medications (Valsacor 160 mg (valsartanum), Valsacombi 160/12 (valsartanum and hydrochlorothyazide), Concor 5 mg (bisoprolol fumarate) and Embrantil 90 mg (urapidilum).

Differential diagnosis of the ulcer of the hard palate clinically included necrotizing sialometaplasia, anesthetic necrosis, Behcet's syndrome, traumatic ulcer, squamous cell carcinoma, traumatic granuloma, deep fungal infections (histoplasmosis, blastomycosis), Wegener's granulomatosis, extranodal NK/T-cell lymphoma (nasal-type), noma, tertiary syphilis, tuberculosis, sarcoidosis¹.

Therapy for candidal infection was given by medical doctor (Fluconazole tablets (50 mg) during 7 days) to the patient, ulcer/fistula was covered using soft intraoral bandage (Reso-Pak, HagerWerken, Duisburg, Germany) and she already had total upper denture



which promoted healing. It took five months for oronasal fistula to heal and this was also consequence of patients immunosupressive therapy, albeit without additional surgical intervention for fistula closure (Picture 2).

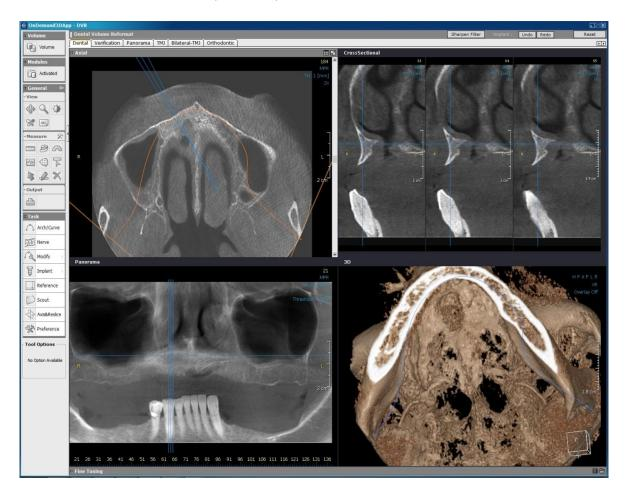

Picture 1. CBCT after the extraction of remnant tooth tip and presence of oronasal communication.

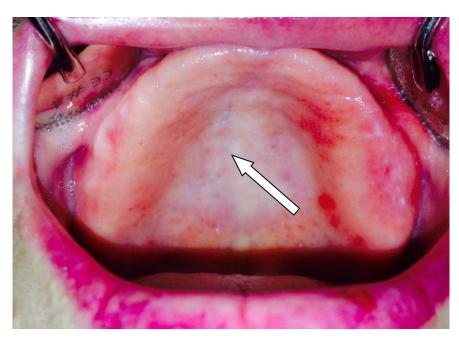

Picture 2. Closure of oronasal fistula after five months.



ACKNOWLEDGMENT

This work was supported by Ministry of Science, Education and Sport of the Republic of Croatia, project number "Salivary markers of oral diseases and their application" (065-0650445-0485).

REFERENCES

- [1] de Hoog GS, Guarro J, Gene J, Figueras MJ. Atlas of Clinical Fungi. 3.1. e-version. Centraalbureau voor Schimmelculture, Utrecht, 2011.
- [2] Neville BW, Damm DD, Allen CM, Bouquot JE. Oral and maxillofacial pathology. Third edition. Saunders, Elsevier; St. Louis, 2009.